

**Open Access** 

# Review of Management of Gastrointestinal Stromal Tumour in Low-Resource Centres

## Seke Kazuma M. E<sup>1</sup>, Bright Chirengendure,<sup>2</sup> Patrick Musonda,<sup>2</sup> Joseph Musowoya,<sup>2</sup> Royd Ngoma,<sup>3</sup> Boniface Kaela,<sup>3</sup> Simunyama Luyando,<sup>3</sup> Kamui Mundia<sup>3</sup>

<sup>1</sup>Consultant Gastrointestinal and Hepatobiliari-Pancreatic Surgical Oncologist and Head of Department of Surgery, Ndola Teaching Hospital, Postal Agency, Ndola, 10101, Zambia

<sup>2</sup>Consultant General Surgeon and <sup>3</sup>Registrar, Department of Surgery, Ndola Teaching Hospital, Postal Agency, Ndola, 10101, Zambia

#### **Article Info**

Received: October 08, 2021 Accepted: October 15, 2021 Published: October 20, 2021

\*Corresponding author: Seke Manase Ephraim Kazuma, Head of Department of Surgery Ndola Teaching Hospital, Postal Agency, Ndola, Zambia, 10101

**Citation:** Kevin E Chukwubuike, (2021) "Retroperitoneal Bronchogenic Cyst Treated by Open Surgery: A Rare Case Report.". International Surgery Case Reports, 3(2); DOI: http://doi.org/03.2021/1.1038.

**Copyright:** © 2021 Kevin Emeka Chukwubuike. This is an open access article distributed under the Creative Commons Attribution License, which permits unrestricted use, distribution, and reproduction in any medium, provided the original work is properly cited.

#### Abstract

Gastrointestinal stromal tumours (GIST) account for 1% to 3% of gastrointestinal tract tumours and are the most common of the mesenchymal tumours. Carcinogenesis of GIST arises in the interstitial cells of Cajal (ICC) and in the myenteric plexus of the gastrointestinal tract due to a mutation of the kinase receptor (KIT, also known as CD117) and the platelet-derived growth factor A (PDGFA) gene leading to activation of the tyrosine kinase receptor. The exact incidence and prevalence of GIST is not known. Symptoms of GIST are non-specific; they present with GI bleeding due to ulceration (50%), abdominal pain (20% to 50%), dysphagia (oesophageal GIST) and GI obstruction (10% to 30%) (7,10). Signs include abdominal mass and fullness. A computerized tomographic (CT) scan is the preferred imaging to evaluate GIST. Diagnosis is confirmed by immunohistochemical (IHC) staining a of biopsy sample for medical treatment tyrosine kinase inhibitors (TKI). Surgical resection with negative microscopic margins is the gold standard treatment of GIST. TKI are required for tumour reduction to increase chances of resectability (neoadjuvant therapy) or to prevent recurrence and reduce the progression of advanced, resectable GIST. Keywords: GIST; gastrointestinal stromal tumour; CD117; KIT; TKI

#### Introduction

Gastrointestinal stromal tumours (GIST) account for 1% to 3% of gastrointestinal tract tumours and 5% to 6% of sarcomas, and are the most common subset of mesenchymal tumours (1–3). GIST have an annual incidence of 10-20 million people per year worldwide (4,5). GIST arise in the submucosa of the gastrointestinal (GI) tract but can also arise outside the GI tract, from the mesentery and greater omentum (extravisceral) (6–8). Carcinogenesis of GIST arises in the interstitial cells of Cajal (ICC) and in the myenteric plexus of the GI due to a mutation of the kinase receptor (KIT, also known as CD117) and the platelet-derived growth factor A (PDGFA) gene, leading to activation of the tyrosine kinase receptor (9,10). In histology, the 3 types of GIST include spindle cell type (70%), epithelioid type (20%) and mixed type (10%) (10,11).

GIST are usually asymptomatic and/or incidentally diagnosed during surgery or on imaging (12,13). Clinical presentation and management of GIST depend on size and location of the tumour and its clinical features (14). Although GIST can arise anywhere in the GI, 70% are gastric, 25% are small intestinal, 5% to 10% are in the colon and rectum, 5% are in the oesophagus and 10% are extravisceral (8).

GIST can appear at any age; median age is 60 years (7,13). Age is an important risk factor for GIST (7). The risk of GIST increases with an increase in mutations, which can be inherited and found in several members of one family (7). Since 95% of GIST are positive for CD117, diagnosis is based on a positive stain of KIT (CD117) on immunohistochemical (IHC) staining (15,16). Surgical resection with clear margins for resectable GIST and for GIST with resectable oligometastasis can be liver or peritoneal metastasis (12,17).

The aim of this paper is to discuss the management of GIST in a Large GIST, of more than 5cm, present with obstruction or low-resource centre.

# History and evolution of GIST

Between 1930 and 1950, stromal tumours were considered to arise **Pathophysiology of GIST** from smooth muscle, based on light microscopic features, and were classified as leiomyoma, leiomyosarcoma leiomyoblastoma (18–20). In 1983, Muzur and Clark (21) introduced the term stromal tumour and were recognized for coordinate GI peristalsis due to mutation of the transmembrane introducing the term with supporting evidence that these protein, a tyrosine kinase receptor. This receptor's intracellular originated from the GI tract and were a distinct entity (22,23). In (juxtamembrane) domain stimulates cell proliferation and cell the mid-1990s, these tumours were discovered to be positive for hyperfunction and inhibits apoptosis, a protooncogene called the CD34, a relatively specific marker for diagnosis (24). In 1998, KIT (CD117) gene (in 95% of patients) or the PDGFA (in 30% of KIT gene mutation was discovered by Hirota et al (25). PDGFA patients lacking KIT gene mutation) (10,28,34,35). While DOG1 was discovered by Heinrich et al (26). The pro-growth signal that is present in 95% of GIST, even in the absence of KIT and leads to development of GIST was identified by Agaram et al (27). PDGFA, its role in the diagnosis of GIST is still uncertain (28). In 2004, DOG, a calcium-dependence chloride channel protein Mutation of the KIT gene leads to uncontrolled and enhanced cell anoctamin found in GIST regardless of the presence of CD117 proliferation (13,28,29). Most mutations are deletion, duplication and PDGFA, was discovered (28); 95% of GIST stain positive for or point mutations that can be primary (original cell mutations) or CD117 and DOG (28).

# **Epidemiology of GIST**

Though the exact incidence and prevalence of GIST is not known, it occurs at all ages, and 90% occur in those older than 40 years of age (4,29). The incidence in males and females is the same; however, a slight male predominance has been observed (28). Geographical location, race and occupation have no attributed risk to the development of GIST (4,29). Between 20% and 30% of GIST are malignant and can present with metastatic disease (4). 2. Most GIST are sporadic, with familial cases reported at 1.4% to 4% (4,29). Familial GIST with autosomal dominance inheritance 3. have been described (29). Familial GIST include neurofibromatosis, Carney-Stratakis syndrome and Carney triad. Carney et al (30) describe the Carney triad as composed of gastric GIST, extra-adrenal paraganglioma and pulmonary chondroma. 5. However, a Carney triad needs to be distinguished from inherited GIST syndrome with paragangliomas, called Carney-Stratakis 6. syndrome (29).

# **Clinical features**

Seventy percent of GIST are symptomatic, 20% asymptomatic and 10% discovered at autopsy (7,13). Though symptoms of GIST are non-specific, they present with GI bleeding due to ulceration (50%), abdominal pain (20% to 50%), dysphagia (oesophageal GIST) and GI obstruction (10% to 30%) (7,10). Signs include abdominal mass and fullness (10). Some GIST present with paraneoplastic symptoms of hypoglycaemia due to the effect of an insulin-like growth factor produced (10). GIST frequently metastasise to the liver (65%), the peritoneum through hematogenous metastasis (25%) and less frequently to the omentum, but rarely through lymphatic metastasis to regional lymph nodes and non-GI organs (31). Hematogenous metastasis to organs outside the abdomen occurs late in advanced disease (13). GIST tend to grow bigger and displace other organs without invading neighbouring organs (13). Caterino et al (32) reported GI bleeding and abdominal pain at 58% and 60%, respectively. Small GIST, up to 2cm, are usually asymptomatic, discovered incidentally during surgical interventions or surveillance for other conditions, until symptoms develop due to enlarging size (14).

bleeding (2,33). Half of GIST are metastatic at presentation (7). Life-threatening haemorrhagic peritonitis may result from a ruptured GIST (4.7).

or GIST carcinogenesis arises from the muscularis propria smooth muscle pacemaker cells known as ICC. The role of ICC is to secondary (because of mutations arising from treatment) (3.13.29). The most common mutations are in exon 11 (the most frequent malignant outcome), while rare mutations are in exon 9 and exon 13 (13).

Histological subtypes of GIST include 4 composed of an epithelioid pattern and another 4 composed of spindle cells (3,28,33). Histological subtypes include the following:

- sclerosing epithelioid variant (polyhedral cells, collagenous 1. stroma deposition, multinucleated and low mitotic rate),
- dyscohesive epithelioid variant (polygonal cells, halo surrounded cells, mild nuclear pleomorphism),
- hypercellular epithelioid variant (highly neoplastic with low mitotic rate).
- sarcomatous epithelioid variant (high cellularity with high 4. mitotic rate),
- sclerosing spindle cell variant (hypocellularity, collagenous stroma and focal calcifications),
- palisading vacuolated spindle variant (commonly gastric location, spindle- and schwannoma-like cells, prominent nuclear vacuolation with low mitotic rate),
- hypercullular spindle variant (dense cell atypia with low 7. mitotic rate), and
- variant (karyomegaly, 8. sarcomatous spindle nuclear hyperchromatism with high mitotic rate).

# **Importance of imaging**

The imaging of choice for diagnosing and evaluating the response to treatment and follow-up of primary and metastatic GIST is contrast-enhanced computer tomography (CECT) (13,28). Magnetic resonance imaging has a comparable yield, adds the advantage of lack of radiation and is accurate for diagnosis (2,10). A fluorodeoxyglucose positron emission tomography (FDG-PET) scan is used to obtain an initial diagnosis and for evaluating the presence of metastatic disease and response to treatment, but is not readily available in low-resource countries due to cost and non-availability in health facilities (13,33). A lack of metabolic response on an FDG-PET scan indicates primary resistance to treatment by tyrosine kinase inhibitors (TKI), while reoccurrence of metabolic activity indicates development of secondary resistance (33).

# **Diagnosis of GIST**

Initial evaluation should start with a thorough history and physical examination, followed by imaging to evaluate the primary tumour and presence of metastasis (10). Preoperative tissue diagnosis is not recommended in resectable tumours strongly suspected to be GIST, but tissue diagnosis may be required in advanced and unresectable GIST, requiring neoadjuvant therapy, or in metastatic GIST, requiring palliative adjuvant therapy with TKI (7,33). Tissue for histopathology can be obtained by endoscopic ultrasound, where available, or image-guided percutaneous biopsy (4,28,33). Pathological diagnosis is supported by tumour morphology and IHC staining of the tissue obtained either by enbloc excision or fine-needle aspiration cytology (FNAC) (2,10). FNAC can be obtained by image guidance (ultrasound or Neoadjvant therapy is required to achieve negative resection for any non-epithelial abdominal tumour (28,29).

### **Management of GIST**

The standard treatment of resectable GIST, which is considered curative, is wide surgical resection with microscopic negative surgical margins (R0) and is considered the gold standard treatment for 80% of GIST (4,6,7,28). Tumour adherence to neighbouring organs or invasion of adjacent organs, mitotic index and tumour size are important factors that guide treatment choice (7,28). Unresectable GIST, defined as GIST that is locally advanced, metastatic or too big to achieve a negative resection margin, is treated with neoadjuvant TKI or adjuvant TKI (7,15,28). According to the National Comprehensive Cancer Network (NCCN) guidelines, GIST smaller than 2cm should be managed conservatively, with follow-up by imaging and Adjuvant therapy endoscopic ultrasound-guided (EUS) FNAC to assess the risk of malignancy (28,36). Any size GIST with high risk of malignancy TKI is recommended in those with GIST that are high-risk, should be treated by complete surgical resection (7,36). The risk of GIST is assessed by mitotic index (with mitoses more than 5 mitoses/50 high power field [HPF]) and an increase in tumour adjuvant treatment after surgical resection because it has the size; these are associated with a worse outcome (15,36).

perforation at surgery and primary organ of origin (6,7,29). GIST without adjuvant treatment with TKI have an overall According to Miettinen's criteria (6,7),

- 1. low-risk.
- 2. high-risk;
- 3. while larger than 10cm and more than 5 mitoses/50 HPF are while 2-year survival after imatinib was 70%. high-risk;
- 4. all intestinal GIST larger than 5cm and more than 5 mitoses/50 HPF are high-risk, while smaller than 5cm and fewer than 5 mitoses/50 HPF are low-risk.

### **Medical management**

Treatment with TKI is recommended in GIST that are resectable Gene sequencing of a biopsy or FNAC sample is required before lymph nodes after dissection (14,36). However, Madhavan et al treatment with medical therapy (neoadjuvant or adjuvant therapy) (14) report occurrence of a positive lymph node after total

to determine tumour response as mutation to PDGFA; 10% of other mutations show no response to TKI (7,12). However, there is no established criteria to measure tumour response (17).

The TKI available for medical treatment of GIST include imatinib for TKI mutation or avapritinib for PDGFA mutations (first line) and suratinab (second line, because it it inhibits many KIT, PDGFA and vascular endothelial growth factor alpha tyrosine kinases), with no other regimen if these two TKI fail (13,28,36). Patients with undetectable KIT, PDGFA or known mutations resistant to TKI may not benefit from treatment with TKI (2).

### **Neoadjuvant therapy**

endoscopic) (4,28,33). Diagnosis is confirmed by the presence of margins and lowers surgical morbidity (by reducing extent of CD117 on IHC (7,13,28). GIST should be a differential diagnosis resection and lowering bleeding at surgery) (14,28). Neoadjuvant therapy is also indicated in organ-sparing or function -paring surgery such as esophagectomy for oesophageal GIST (28). NCCN guidelines recommend neoadjuvant therapy for those with resectable disease but with significant morbidity, borderline resectable disease, resectable recurrent or metastatic disease (36). Neoadjuvant therapy is recommended for 4 to 6 months, but such treatment should be decided on individual basis (36). Imaging is used to detect the response to neoadjuvant therapy (12,13,33). Stamatakos et al (4) report that reduced tumour size and vascularisation as a response to neoadjuvant therapy result in reduced chances of tumour rupture and peritoneal implantation. Some studies have reported unexpected, good responses in metastatic GIST to neoadjuvant therapy, with downsizing of GIST from unresectable to resectable (4,12).

resectable with tumour rupture, unresectable, recurrent, or metastatic (2,29,36,37). Imatinib has been recommended as benefit of reducing recurrence after surgery (36,37). Imatinib can High-risk GIST is defined by mitotic rate, tumour size, tumour also be used in palliative treatment of GIST (36,37). Resected survival (OS) of 35% at 5 years (29). Adjuvant therapy is GIST smaller than 5cm and fewer than 5 mitoses/50 HPF are continued for 3 years to reduce tumour recurrence (29,36). Beham et al (29) report a 5-year OS of 54% in those with advanced GIST, GIST larger than 5cm and more than 5 mitoses/50 HPF are with 19 months median survival, and 12 months in those with recurrent disease. Stamatakos et al (4) report 50% response to gastric GIST up to 10cm and 5 mitoses/50 HPF are low-risk, imatinib in a prospective trial; 50% to 75% had stable disease,

#### **Surgical treatment**

Currently, surgical resection is the gold standard and aims at achieving a negative resection margin (en-bloc resection of local disease including involved adjacent organs) without tumour rupture (6,7,36). Surgical resection of primary localised disease offers a 5-year OS of 48% to 70% (7). Beham et al (29) report that but with significant morbidity, borderline resectable (to shrink the complete resection is associated with a 5-year OS of 42%, and tumour and increase negative resection margins), locally 19% if resection is incomplete. Formal lymph node dissection is advanced (invasion of adjacent organs), metastatic or recurring not advised by current guidelines (13,36). Lymph node metastasis (1,6,36). TKI can be used in neoadjuvant and adjuvant therapy. is not common in GIST, and most studies have reported negative

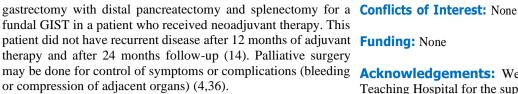

Surgical resection with microscopic negative margins can be achieved by open surgery (especially for large GIST) or Ethics approval: Not applicable minimally invasive surgery (laparoscopic or robotic) (7,29). Lowresource centres tend to perform open surgery due to the cost of laparoscopic or robotic surgery (7,13,29).

### Prognosis

All GIST are considered malignant until proven otherwise, even though tumour mitotic index and tumour size are the most 2. important prognostic factors (4,13). Coe et al (38) investigated mortality in GIST smaller than 2cm and found mortality rates of 34% in regionally advanced GIST, 34.4% in metastatic GIST and 5.5% in localised GIST. GIST cannot be considered benign 3 simply on account of small size (36,38). Bischof et al (1) report a 3-year OS after surgery for locally advanced at 87%, while recurrent or metastatic disease had an OS of 80%.

### **Outcome**

Complete resection without tumour rupture avoids peritoneal seeding, intra-abdominal tumour recurrence and tumour recurrence in a surgical scar, while liver metastasis is 6. hematogenously spread (7,12,13). Complete resection with negative margins has a 5-years OS of 60% (12). Complete resected GIST has a liver recurrence of 65%, peritoneal 7. recurrence of 50% and both liver and perineal recurrence of 20% (4). Though microscopic negative resection margins have a 5-year OS of 48% to 65%, OS is determined by tumour size and mitotic 8. index and not by negative resection margins (4). High-risk GIST should receive neoadjuvant or adjuvant therapy with imatinib to improve outcome. Lim (33) reports that in a study with 170 patients who underwent complete resection with microscopic negative margins and adjuvant therapy with imatinib, median survival was 7.3 years to 8.7 years.

#### **Follow-up**

The outcome of GIST is unpredictable, and therefore long followup is required (4,36,37). Follow-up should be done with history and physical exam every 3 to 4 months for 2 years, then every 6 months for 2 years, and yearly afterwards (36,37). NCCN guidelines recommend follow-up with imaging (CT/CT-PET) every 3 to 6 months for 3 to 5 years, and then yearly thereafter (36). Blood tests can be done yearly (36,37).

#### Conclusion

GIST are rare, non-epithelial GIT tumours that arise from ICC 13. Kale SS, Sachdev MS, Ismail MK, Davila R, Tombazzi CR. with an unpredictable clinical course and high chances of malignancy. The preferred imaging for GIST is CECT scan. Preoperative diagnosis is not required for resectable GIST, except where neoadjuvant therapy for borderline resectable or resected 14. high-risk GIST, or if the tumour is unresectable and requires adjuvant therapy. Tumour size and mitotic index are the most important prognostic factors in the management of GIST.

Acknowledgements: We thank the management of Ndola Teaching Hospital for the support.

# References

- Bischof DA, Kim Y, Blazer DG, et al. (2014). Surgical 1. management of advanced gastrointestinal stromal tumors: an international multi-institutional analysis of 158 patients. J Am Coll Surg. 219(3):439-449.
- Lamba G, Gupta R, Lee B, Ambrale S, Liu D. (2012). Current management and prognostic features for gastrointestinal stromal tumor (GIST). Exp Hematol Oncol. 1(1):14. Available from: 10th September 2021
- Boșoteanu M, Boșoteanu C, Deacu M, Așchie M. (2011). Differential diagnosis of a gastric stromal tumor: case report and literature review. Rom J Morphol Embryol. 52(4):1361-1368.
- Stamatakos M, Douzinas E, Stefanaki C, et al. (2009). 4 Gastrointestinal stromal tumor. World J Surg Oncol. 7:61.
- Liu P, Tan F, Liu H, et al. (2020). Skin metastasis of 5. gastrointestinal stromal tumors: a case series and literature review. Cancer Manag Res. 12:7681-7690.
- Yasemin A, Mehmet B. (2019). Gastrointestinal stromal tumor: diagnosis and management. Int J Surg Res Pract. 6093.
- El-Menyar A, Mekkodathil A, Al-Thani H. (2017). Diagnosis and management of gastrointestinal stromal tumors: an upto-date literature review. J Cancer Res Ther. 13(6):889-900.
- Popivanov G, Tabakov M, Mantese G, et al. (2018). Surgical treatment of gastrointestinal stromal tumors of the duodenum: a literature review. Transl Gastroenterol Hepatol. 3:71.
- 9. Flores-Funes D, Lirón-Ruiz RJ, Pérez-Guarinos CV, et al. (2017). Clinical and pathological features of gastrointestinal stromal tumors (GIST) in a single institution: a descriptive atudy and review of the literature. Cirugía Española (English Ed). 95(7):391-396.
- 10. Marcella C, Shi RH, Sarwar S. (2018). Clinical overview of GIST and its latest management by endoscopic resection in upper GI: a literature review. Gastroenterol Res Pract. 2018:6864256.
- 11. Yang J, Yan J, Zeng M, Wan W, Liu T, Xiao JR. (2020). Bone metastases of gastrointestinal stromal tumor: a review of published literature. Cancer Manag Res. 12:1411-1417.
- 12. Rodrigues JBSR, Campanati RG, Nolasco F, Bernardes AM, Sanches SR, Savassi-Rocha PR. (2019). Pre-operative gastric gist downsizing: the importance of neoadjuvant therapy. Arq Bras Cir Dig. 32(1):10-12.
- (2008). A case and literature review of complicated gastrointestinal stromal tumors. Gastroenterol Hepatol. 4(9):650-657.
- Madhavan A, Phillips AW, Donohoe CL, et al. (2018). Surgical management of gastric gastrointestinal stromal tumours: comparison of outcomes for local and radical resection. Gastroenterol Res Pract. 2018:2140253.

 Crossed D, Signokić M, Novak J, et al. (2019). Case report and literature review: patient with gastroduodenal intussusception due to the gastrointestinal stromal tumor of 33. the lesser curvature of the gastric body. BMC Surg. 19(1):3– 8.

- Prablek M, Srinivasan VM, Srivatsan A, et al. (2019). Gastrointestinal stromal tumor with intracranial metastasis: case presentation and systematic review of literature. BMC Cancer. 19(1):1–7.
- Shah K, Chan KKW, Ko YJ. (2017). A systematic review and 35. network meta-analysis of post-imatinib therapy in advanced gastrointestinal stromal tumour. Curr Oncol. 24(6):e531e539.
  36.
- Antonioli DA. (1989). Gastrointestinal autonomic nerve tumors. Expanding the spectrum of gastrointestinal stromal tumors. Arch Pathol Lab Med. 113(8):831-833. PMID: 2474285.
- 19. Appelman HD. (1986). Smooth muscle tumors of the gastrointestinal tract. What we know now that Stout didn't know. Am J Pathol. 10:83–99.
- Franquemont DW. (1995). Differentiation and risk 38. assessment of gastrointestinal stromal tumours. Am J Pathol. (103):41–47.
- 21. Mazur MT, Clark HB. (1983). Gastric stromal tumors. Reappraisal of histogenesis. Am J Surg Pathol. 7(6):507-519.
- 22. Miettinen M, Virolainen M, Maarit-Sarlomo-Rikala. (1995). Gastrointestinal stromal tumors--value of CD34 antigen in their identification and separation from true leiomyomas and schwannomas. Am J Surg Pathol. 19(2):207-216.
- 23. Mikhael AI, Bacchi CE, Zarbo RJ et al. (1994). CD34 expression in stromal tumors of the gastrointestinal tract. Appl Immunohistochem Philadelphia Lippincott-raven Publ. 2:89–93.
- Corless CL, Fletcher JA, Heinrich MC. (2004). Biology of gastrointestinal stromal tumors. J Clin Oncol. 22(18):3813– 3825.
- Hirota S, Isozaki K, Moriyama Y, et al. (1998). Gain-offunction mutations of c-kit in human gastrointestinal stromal tumors. Science. 279(5350):577-580.
- Heinrich MC, Corless CL, Duensing A, et al. (2003). PDGFRA activating mutations in gastrointestinal stromal tumors. Science. 299(5607):708-710.
- 27. Agaram NP, Wong GC, Guo T, et al. (2008). Novel V600E BRAF mutations in imatinib-naive and imatinib-resistant gastrointestinal stromal tumors. Genes Chromosomes Cancer. 47(10):853-859
- Ahmed M. (2020). Recent advances in the management of gastrointestinal stromal tumor. World J Clin Cases. 8(15):3142-3155.
- 29. Beham AW, Schaefer IM, Schüler P, Cameron S, Ghadimi BM. (2012). Gastrointestinal stromal tumors. Int J Colorectal Dis. 27(6):689–700.
- Carney JA, Sheps SG, Go VL, Gordon H. (1977). The triad of gastric leiomyosarcoma, functioning extra-adrenal paraganglioma and pulmonary chondroma. N Engl J Med. 296(26):1517-1518.
- 31. Nishida T, Blay JY, Hirota S, Kitagawa Y, Kang YK. (2016). The standard diagnosis, treatment, and follow-up of gastrointestinal stromal tumors based on guidelines. Gastric Cancer. 19(1):3-14.
- 32. Caterino S, Lorenzon L, Petrucciani N, et al. (2011). Gastrointestinal stromal tumour: correlation between

symptoms at presentation, tumour location and prognostic factors in 47 consecutive patients. World J Surg Oncol. 9:13.

- Lim KT. Surgical treatment of gastrointestinal stromal tumors of the stomach: current status and future perspective. Transl Gastroenterol Hepatol. 2017;2:104. doi:10.21037/tgh.2017.12.01
- 34. Gervaz P, Huber O, Morel P. (2009). Surgical management of gastrointestinal stromal tumours. Br J Surg. 96(6):567– 578.
- Tornillo L, Terracciano LM. (2006). An update on molecular genetics of gastrointestinal stromal tumours. J Clin Pathol. 59(6):557–563.
- DeMatteo RP, Lewis JJ, Leung D, Mudan SS, Woodruff JM, Brennan MF. (2000). Two hundred gastrointestinal stromal tumors: recurrence patterns and prognostic factors for survival. Ann Surg. 231(1):51-58.
- Koo DH, Ryu MH, Kim KM, et al. (2016). Asian consensus guidelines for the diagnosis and management of gastrointestinal stromal tumor. Off J Korean Cancer Assoc. 48(4):1155–1166.
- Coe TM, Fero KE, Fanta PT, et al. (2016). Population-based epidemiology and mortality of small malignant gastrointestinal stromal tumors in the USA. J Gastrointest Surg. 20:1132–1140.